Heavy menstrual bleeding: diagnosis

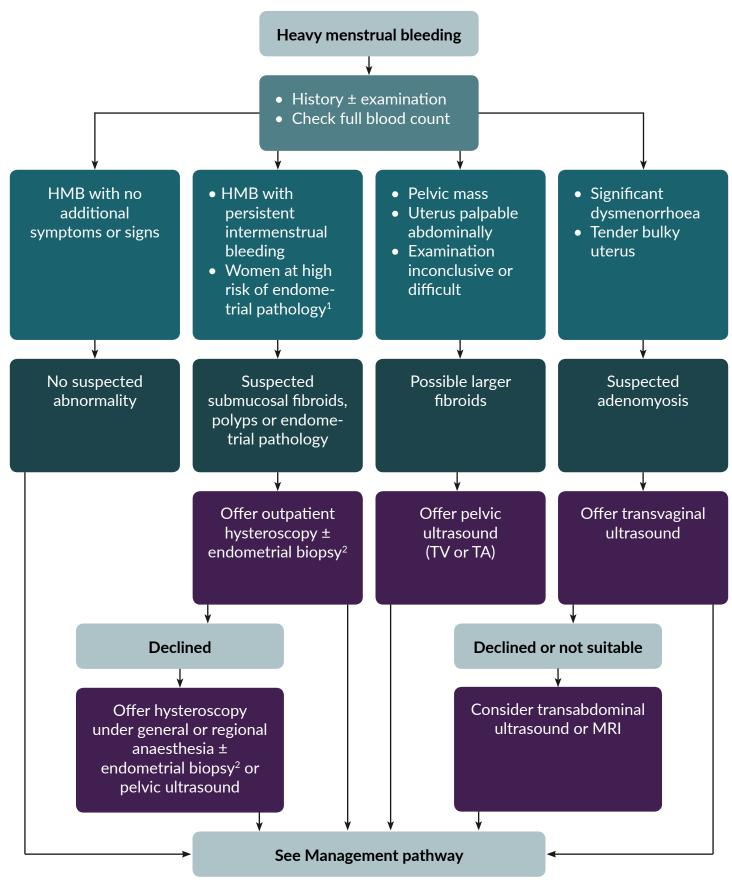

HMB: heavy menstrual bleeding; MRI: magnetic resonance imaging; TA: transabdominal; TV: transvaginal

¹ For example, women with persistent intermenstrual or persistent irregular bleeding and women with infrequent bleeding who are obese or have polycystic ovary syndrome, women taking tamoxifen, women for whom treatment for HMB has been unsuccessful 2 If high risk for endometrial pathology (see footnote 1)

