# ORTHOPAEDICS





# EDITOR: MICHAEL HELD UNIVERSITY OF CAPE TOWN'S ORTHOPAEDIC DEPARTMENT

# Tuberculosis of the spine

#### by Robert Dunn

# Learning objectives

- 1. Identify clinical features of spinal tuberculosis.
- 2. Recognise imaging features of spinal tuberculosis.
- 3. Approach to definitive diagnosis.
- 4. Understanding medical therapy and surgical indications.

# Introduction

Tuberculosis (TB) is a devastating infection in the developing world with 10.4 million new cases and 1.8 million deaths globally in 2015. South Africa has one of the highest prevalences at 1%, predominately in the socio-economic poorer communities, but TB is increasinglyseen among immigrants in the Western world. In Sub-Saharan Africa the co- existence of HIV drives the disease further. TB reaches the musculoskeletal system by haematogenous spread in roughly 5% of cases, half of which result in spinal tuberculosis (sTB).

# **Clinical presentation**

Patients with a history of immunecomprise from malnutrition and particularly HIV are at increased risk. Known contacts increase the likelihood, but with the widespread prevalence patients may not be aware of their contact.

**Constitutional symptoms of weight loss, fatigue and night sweats** may be present. There is an insidious onset of back pain in the area of involvement, most commonly thoracic. The pain is often not severe until late and spinal destruction has occurred. There may be radicular pain radiating around the chest or down the legsdepending on thoracic or lumbar involvement, respectively. When there is advanced abscess formation or bony collapse and spinal cord compression, patients will experience progressiveweakness and deteriorating ambulatory function, with associated loss of sensationand eventually incontinence.

On examination they may be cachectic but surprisingly many remain overweightdespite the chronic illness. They may be pyrexial but often not. There may be a draining sinus over or adjacent to the spine, groin or a fluctuant mass. There maybe evidence of a gibbus, i.e. posterior bonyprominence of the exaggerated spinous process due to vertebral body destruction, collapse and kyphosis.

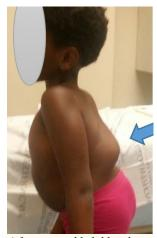

A four-vear-old child with a thoracolumbar gibbus due to kyphotic collapse of the spine

A neurological examination may reveal a sensory level, below which there is alteredor absent sensation indicating the level of disease. -which correlate with neurological function. Motor involvement will confirm this. Depending on the level of spinal cord involvement and stage of disease, the neurological status may initially be flaccid before becoming more typical upper motor neuron like with spasticity.

# **Diagnostic workup**

Basic bloods may reveal an anaemia of chronic disorders-normocytic, normochromic. The white cell count is invariably normal incontrast to pyogenic infections. There may be a lymphocytosis on the differential until associated with HIV, when there may be a lymphopaenia. The platelets are often raised. In children a provocative intra-dermal inoculation with attenuated TB (Mantoux, Tine, Heaf) may indicate active disease if there is an excessive response at 48 hours. Unfortunately due to BCG vaccination and likely exposure in

the community, all patients will respond making interpretation qualitative. Likewise very ill patients with suppressed cellular immunity may not respond despite having active disease.

A chest X-ray may confirm associated active pulmonary TB; it is generally not the case, but subtle evidence of previous TB maybe evident. AP and lateral spine X-rays may be normal in early disease but unlikely as most presentlate. The typical features are para-spinal abscess, para-discal vertebral body collapseand kyphosis. This differentiates sTB from pyogenic discitis where the latter is usually far more painful, earlier disc destruction with disc height loss and minimal bony destruction. A CT scan may be useful in delineating bony destruction, but generally a MRI is far more useful as it confirms the paraspinal abscess, thespinal cord compression and spinal cord signal

The MRI will also identify non-contiguous lesion seen in up to 16% of sTB.

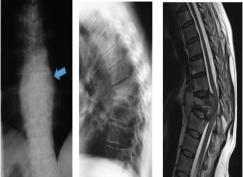

Typical X-ray features of sTB with paraspinal abscess shadow on the AP X-ray (left) and vertebral body collapse on the lateral X-ray (middle) and MRI (right). Note the two body involvement, as evidenced by visualising the pedicles and posterior elements. The MRI confirms the anterior column *destruction, pus anteriorly and epidurally* compressing the compressing the spinal cord in a mvelopathic patient.

# **Differential diagnosis**

TB is the great mimicker and can be confused with many other pathologies. It needs to be differentiated specific in1-2 days. from other causes of infection and tumours. Tumours generally involve one body, whereas sTB two (one either side of the disc). However on occasion sTB can involve one body leading to confusion. A large associated abscess on theMRI generally points to TB. Pyogenic spondylodiscitis, staphylococcal aureus and the gram negatives typically causeacute, severe pain, as opposed to the Management insidious onset of sTB. Bacteria generally cause disc pathology with loss of disc height on X-ray and hyperintense signal in the disc on MRI. The disc is generally preserved until late in sTB. Due to the more acute nature of pyogenic infection, there is less bony destruction and seldom kyphosis. Less commonly parasitic infections such as Hydatid (echinococcus), fungi and rare bacteriasuch as 'cat scratch disease' can cause spine infection. Thus despite TB being common, a wide differential should be obtained.

# **Definitive diagnosis**

A biopsy is mandatory to confirm the diagnosis. This may be done as an outpatient via CT guided biopsy with a suitably large core needle under local anaesthetic and sedation. The yield is operator and sample size dependant. Otherwise an open biopsy can be performed in theatre as an isolated procedure or part of a surgical debridement, spinal cord decompression and reconstructionprocedure. Tissue and pus should be sent for MC&S, TB culture, PCR (GeneXpert) and histology. The MC&S will confirm a bacteria cause, whereas TB culture remainsthe most sensitive and gold standard for TB diagnosis. It unfortunately

takes up to 6 weeks for the result, whereas Gene Xpert is 90-95% sensitive and Histology is diagnostic if AFBs are seen, which is seldom, as sTB is a pauci-bacterialdisease, but suggestive if there are necrotising granuloma present. TB drug sensitivities are confirmed on GeneXpert and culture.

# Medical

The mainstay of management is medical with combination agent Rifafour - rifampicin, isoniazid, pyrazinamide and ethambutol. We recommend all drugs for a minimum of 9 months due to the poor penetration ofparaspinal pus and granuloma. Should the patient feel clinically better, gain weight, ESR normalise and X-ray show signs of healing (sclerosis), we would stop and observe 3 monthly. Should there be ongoing concern, the drugs would be continued. During this period, vigilance should be maintained for the drug side effects of visual impairment and hepatitis. As vision cannot be assessed in young children, the ethambutol is omitted. In patients with co-existent HIV, the ESR usually remains high and can be ignored if the patient is otherwise improving. During this period dietary optimisation ismandatory.

# Surgery

## Surgical indications for sTB

for diagnosis (biopsy)
to drain a large abscess that would otherwise take a long time to resorb
decompress the spinal cord in the cases of functional impairment
to stabilise a mechanically unstable / kyphotic spine

Surgery with above indications will usually involve resection of diseased tissue, restoration of normal spinal alignment, reconstruction typically with an allograft humeral shaft from the bone bank, and support of the correction with titanium screws and rods. Surgery is always supported by medical therapy. With this approach, almost all spinal TB patients will recover neurologically, even those that have lost full motor and sensory function. Editor: Michael Held Conceptualisation: Maritz Laubscher & Robert Dunn Cover design: Carlene Venter (Creative Waves Brand Design) Developmental editing and design: Vela Njisane and Phinda Njisane

### **ABOUT THE BOOK**

Informed by experts: Most patients with orthopaedic pathology in low to middle-income countries are treated by non-specialists. This book was based on a modified Delphi consensus study\* with experts from Africa, Europe, and North America to provide guidance to these health care workers. Knowledge topics, skills, and cases concerning orthopaedic trauma and infection were prioritised. Acute primary care for fractures and dislocations ranked high.

Furthermore, the diagnosis and the treatment of conditions not requiring specialist referral were prioritised.

\* Held et al. Topics, Skills, and Cases for an Undergraduate Musculoskeletal Curriculum in Southern Africa: A Consensus from Local and International Experts. JBJS. 2020 Feb 5;102(3):e10.

### THE LION

The Learning Innovation via Orthopaedic Network (LION) aims to improve learning and teaching in orthopaedics in Southern Africa and around the world. These authors have contributed the individual chapters and are mostly orthopaedic surgeons and trainees in Southern Africa who have experience with local orthopaedic pathology and treatment modalities but also in medical education of undergraduate students and primary care physicians. To centre this book around our students, iterative rounds of revising and updating the individual chapters are ongoing, to eliminate expert blind spots and create transformation of knowledge.

### DISCLAIMERS

Although the authors, editor and publisher of this book have made every effort to ensure that the information provided was correct at press time, they do not assume and hereby disclaim any liability to any party for any loss, damage, or disruption caused by errors or omissions, whether such errors or omissions result from negligence, accident, or any other cause.

This textbook is not intended as a substitute for the medical advice of physicians. The reader should regularly consult a physician in matters relating to his/her health and particularly with respect to any symptoms that may require diagnosis or medical attention.

The information in this book is meant to supplement, not replace, Orthopaedic primary care training. The authors, editor and publisher advise readers to take full responsibility for their safety and know their limits. Before practicing the skills described in this book, be sure that your equipment is well maintained, and do not take risks beyond your level of experience, aptitude, training, and comfort level.

The individual authors of each chapter are responsible for consent and rights to use and publish images in this book.

© The Authors 2021



Licensed under a Creative Commons Attribution (CC BY) 4.0 International Licence.

# ACKNOWLEDGEMENTS

This work was carried out with the aid of a grant from the International Development Research Centre, Ottawa, Canada. Thanks to Johan Fagan, Michelle Willmers and Glenda Cox for their mentorship and support.